

European Journal of Medicinal Plants

32(8): 50-59, 2021; Article no.EJMP.73942

ISSN: 2231-0894, NLM ID: 101583475

Beneficial Role of Ginger Powder (*Zingiber officinale*) against Acephate-induced Reprotoxicity in Adult Male Rats

V. Madhavi¹, U. Kanchana Ganga¹, S. B.Sainath^{2*} and B. Kishori^{1*}

¹Department of Biotechnology, Sri Padmavati Mahila Visvavidyalayam (Women's University), Tirupati, A.P.. India.

²Department of Biotechnology, Vikrama Simhapuri University, Nellore, A.P., India.

Authors' contributions

This work was carried out in collaboration among all authors. All authors read and approved the final manuscript.

Article Information

DOI: 10.9734/EJMP/2021/v32i830410

Editor(s)

(1) Dr. Paola Angelini, University of Perugia, Italy.

(2) Dr. Patrizia Diana, University of Palermo, Italy.

(3) Prof. Marcello Iriti, Milan State University, Italy.

Reviewers

(1) Stanko Stoyanov Stankov, University of Food Tehnologies, Bulgaria.
(2) Mahmud Yerima Iliyasu, Abubakar Tafawa Balewa University, Nigeria.
Complete Peer review History: https://www.sdiarticle4.com/review-history/73942

Original Research Article

Received 04 July 2021 Accepted 14 September 2021 Published 14 September 2021

ABSTRACT

Aims: The present study was aimed to investigate the protective role of ginger against acephate-induced testicular toxicity in adult rats.

Methodology: Rats were allocated into four groups where animals in group I served as controls, while animals in group II, III and group IV were treated as experimental rats. Rats in groups II, III and IV were treated with acephate (50mg/kg body weight), ginger (100mg/kg body weight) and combination of both acephate and ginger, respectively over a period of 60 days. After completion of experimental period sperm count, sperm viability, sperm motility, sperm membrane integrity, testicular steroidogenic marker enzymes (3 β -HSD and 17 β -HSD, serum testosterone and testicular architecture was performed in both control and experimental rats.

Results: Relative weights of reproductive organs, sperm count, sperm viability, sperm motility and sperm membrane integrity were significantly decreased in acephate treated rats over controls. Acephate administration also reduced the circulatory levels of testosterone associated with a significant reduction in the testicular steroidogenic marker enzymes (3β-HSD and 17β-HSD) in rats.

*Corresponding author: E-mail: battinikishori@gmail.com;

The testicular architecture was disrupted in acephate intoxicated rats. In contrast, ginger administration significantly recovered the acephate-induced suppressed selected reproductive parameters with increased circulatory levels of testosterone and restoration of sperm endpoints in as compared to acephate alone treated rats. No significant changes were observed in any of the selected reproductive endpoints in ginger treated rats as compared to controls.

Conclusion: The results can be concluded that supplementation of ginger mitigates the negative effects of acephate on male reproductive health via amelioration of testicular setroidogenesis and spermatogenesis and epididymal sperm maturation events in rats.

Keywords: Acephate; ginger; sperm parameters; testosterone; steroidogenic enzymes.

1. INTRODUCTION

Nowadays there is a major concern towards the infertility related problems in populations at reproductive age. Several studies have shown that environmental toxicants underlie one of the major route causes for male infertility [1-3]. However, the exact mechanisms are not clarified. broad spectrum of Among environmental pollutants. adverse effects the organophosphates (OPs) on humans and wildlife are alarming [4-6]. OPs are esters of phosphoric and thiophosphoric acids and their basic mode of action are linked to their ability to inhibit action of acetylcholinesterase [7]. During the past two decades, the endocrine disrupting properties of OPs have been explored and many studies have shown that OPs disrupt the hormone-dependent physiological functions including reproduction [8-10]. Acephate is one of the widely used insecticides to protect agricultural crops, horticulture, viticulture in a variety of fields, fruits and aphids in vegetables. It is estimated that every year almost millions of Kilograms of acephate have been released into environment, which in turn cause acephate accumulation in the food items [11]. The mode of action of acephate is believed to be inhibition of neurotransmitter, acetylcholinesterase (AchE) [12]. Many studies in experimental animals have shown that acephate is not target specific and thus, may be harmful to humans and wild life following exposure to acephate [13]. In congruent to this notion, it has been shown that acephate exposure leads neurotoxicity, mutagenicity, carcinogenicity, and cytotoxicity in rodent models [14-16]. With regard to male reproduction, it has been shown that acephate exposure leads to reduction in testis weights, deterioration of sperm motility and its density, inhibition of testosterone synthesis from the testicular Leydig cells [13, 17-21].

In the current scenario, neutraceuticals that can able to protect the male reproductive health

against environmental toxicants is one of the major areas of Ethnopharmacology [22-24]. The rhizome of ginger plant (Zingiber officinale) is one of the widely used food commodities all over the world. The pharmacological properties of well acknowledged Supplementation of ginger in diet offers many health benefits including antioxidant, anti-platelet, anti-tumor. antidiabetic, anti-rhinoviral, hepatotoxicity, and anti-arthritic effects [28-30]. The positive effect of ginger on male reproductive health is well established is well 32]. appreciated [31, The steroidogenic properties of ginger were reported in male rats [29]. Gingers protective role has also been studied in rats treated with various testicular toxins such as cisplatin [33], cyclophosphamide [34], sodium arsenate [35], gentamicin [31] and lead [36].

Considering the facts that a) ginger with its steroidogenic properties antioxidant and spermatogenic and promotes testosterone biosynthesis and protects testis against oxidative injury and b) acephate-induced testicular toxicity occurs via oxidative stress and inhibition of testosterone synthesis from the Leydig cells and c) it is conceivable that the supplementation of ginger protects testis and its functions against acephate-induced oxidative toxicity. accomplish this rationale, the probable effect of ginger on male reproductive health in rats subjected to acephate exposure was studied. The results indicated that supplementation of ginger protects testicular functions in acephate treated rats.

2. MATERIALS AND METHODS

2.1 Procurement and Maintenance of Experimental Animals

The test animals, healthy rats of Wistar strain were purchased from an authorized vendor (M/S Raghavendra Enterprises, Bangalore, India). The

rats after their arrival were maintained in polypropylene cages (18" x 10" x 8") containing sterilized paddy husk as bedding material. All the rats during acclimatization period were provided with standard rat chow and water *ad libitum*. The rats were maintained under controlled laboratory conditions such as air conditioned room maintaining a temperature between 24°C to 27°C with a 12-hour light and 12-hour dark cycle..

2.2 Chemicals

Acephate (Chemical name- O, S-dimethyl acetylphosphoramidothioate; Trade name-Orthene) (Image) purchased in a local pesticide shop, (Sri Venkateswara Pesticides) and dried ginger powder were purchased from Narasimha Ayurvedics respectively. The other chemicals were purchased from Himedia Pvt. Ltd.

Image 1. Structure of acephate

2.3 Experimental Design

Male rats (90 days old) were allocated into four groups (n=8 per group). Animals in group 1 were considered as controls and they received only drinking water. Rats in group 2 and 3 received acephate orally (50 mg/Kg body weight) in drinking water and ginger via gavage (100 mg/Kg body weight in drinking water respectively over a period of 60 days, whereas rats in group 4 received combination of both acephate (50 mg/Kg body weight) and ginger (100 mg/Kg body weight) over a period of 60 days. In order to evaluate the toxic effect of acephate on spermatogenesis, a time line of 60 days was selected because in rats, completion of one spermatogenic cycle requires approximately 60 days [37-38]. The doses selected for acephate and ginger were based on previous. After completion of 60 days, the rats from control and experimental groups were sacrificed by cervical dislocation and the selected reproductive endpoints were determined. The organs were immediately isolated and weighed to its nearest milligram using Shimadzu balance. The relative weights of the reproductive organs were determined by using the formula:

Tissue somatic index (TSI) = weight of the organ/total weight of the animal x 100

2.4 Sperm Parameters

Epididymis tissue was used to evaluate the endpoints. Briefly, the epididymal sperm secretions obtained in physiological saline was used to determine the sperm count [39], sperm motility [39], sperm viability [40] and sperm membrane integrity using hypo-osmotic swelling test (HOS-T) [41]. Sperm count was determined using Neubauer haemocytometer and the sperm concentration refers to the number spermatozoa per ml epididymal plasma and were expressed as millions/ml. The percent motility was determined by counting motile/non motile observing under Olympus sperms the microscope (model no.CX41). Tryphan blue (1%) staining method was used to determine the ratio of live to dead spermatozoa and the viable sperm was expressed in terms of percentage. Sperm membrane integrity was determined using HOS-test, wherein intact sperm when subjected to hypo-osmotic medium, to influx of the medium, the tail coils due to hypo-osmotic stress. The percentage of coiled tails was calculated with the help of the Olympus microscope (model no. CX41).

2.5 Assay of Testicular Steroidogenic Enzyme Activities

The activity levels of 3β-hydroxysteroid dehydrogenase (3B-HSD) and 17_Bhydroxysteroid dehydrogenase (17β-HSD) were estimated in the microsomal fraction of testis Briefly, the testicular tissue homogenized in ice-cold 20 mM Tris HCl buffer (pH 8.2) and the microsomal fraction (enzyme source) was separated using centrifugation. The absorbance at 340 nm was measured at 20 sec intervals for 3 min in **UV-VIS** spectrophotometer (Hitachi model, U-2001) against the reagent blank containing all the components, except the enzyme source. The enzyme activities were expressed in µ moles of NAD converted to NADH/mg protein/min (3β-HSD) and μ moles of NADPH converted to NADP/mg protein/min (17β-HSD). For the analysis of enzymes, zero order kinetics was followed. Preliminary standardization regarding linearity with respect to time of incubation and enzyme concentration was also performed and recorded.

2.6 Histological Analysis of Testis

Immediately after isolation, Testes were cleared from the adhering tissues and fixed individually in Bouin's fixative for 24 h. The fixed specimens were dehydrated in ascending alcoholic series and after clearing in xylol, embedded in paraffin wax. Sections at 6 µm thickness were made. The sections were stained with hematoxylin followed by eosin [43] and examined under Olyrnpus microscope (Model no: BX41TF). Photomicrographs were taken using Olympus microscope (Model No: BX41TF).

2.7 Assay of Serum Testosterone

Blood sample was collected from the heart of each animal prior to necropsy. The serum was separated by centrifugation at 2,000 X g for 5 min after overnight storage at 4°C and stored at -80°C until assayed. Radio immune assay (RIA) for serum testosterone was analysed according to method described by Rao *et al.* [44].

2.8 Statistical Analysis

Data were statistically analyzed using one-way analysis of variance (ANOVA) followed by Dunnett's multiple comparison test. The data were presented as mean \pm SD and values p<0.05 were considered significant. All statistical tests were performed using Statistical Package for Social Sciences (SPSS), version 16.0.

3. RESULTS

During the experimental period, none of the animals from control and experimental groups were excluded from the present study. No clinical signs of toxicity such as lethargic movements, salivation, and loss of hair were noticed in acephate treated groups. No mortality was observed in any of control and experimental groups.

The relative weights of testis and epididymis were significantly decreased in acephate treated rats over controls (Table 1). On the other hand, the relative weights of reproductive organs were significantly increased in acephate plus ginger treated rats over acephate treated rats alone. Supplementation of ginger did not show any effect on the relative weights of reproductive organs in adult male rats as compared to controls (Table 1).

Analysis of sperm endpoints revealed that the acephate intoxication deteriorated sperm variables as evidenced by a significant reduction in the sperm count (Fig. 1A), sperm motility (Fig. 1B), sperm viability (Fig. 1C), and number of tail coiled sperm (Fig. 1D), in rats over controls. On the other hand, co-treatment of ginger and acephate showed a marked increase in the selected sperm variables in rats over its respective controls. No significant differences were observed in sperm endpoints between ginger supplemented rats and controls (Figs. 1-4).

The testicular 3β-HSD and 17β-HSD activity levels were significantly decreased in acephate treated rats over control rats. However, rats treated with both acephate and ginger showed a significant increase in the levels of testicular steroidogenase enzymes as compared to acephate treated rats. No significant changes were observed in the activity levels of testicular steroidogenic enzymes in ginger supplemented rats over controls (Table 2). Similar trend was observed with the testosterone levels. Acephate showed a reduction in the circulatory levels of testosterone in rats over controls, while ginger supplementation ameliorated the serum testosterone levels in acephate plus ginger treated rats as compared to its respective controls. However, no significant changes were observed in the serum testosterone levels in ginger alone administered rats over controls (Table 2).

Table 1. Effect of ginger (G) powder on the organ indices of acephate (ACE) treated rats

Parameter	Control	ACE	G	ACE + G
Testes	1.86 ± 0.06	1.14 ± 0.03	$1.89^{\text{ns}} \pm 0.07$	1.79 [*] ±0.05
		(-38.70)	(1.61)	(57.01)
Epididymis	0.70 ± 0.03	$0.52^{\circ} \pm 0.02$	$0.72^{\circ} \pm 0.06$	0.67 ± 0.01
		(-25.40)	(2.85)	(28.84)

Values are mean ± S.D. of eight rats; Values in parenthesis are percentage change from controls; Values with * differ significantly from control at p < 0.05; ns = non significant; For evaluation of 'p' and percent change, for Acephate treated and Ginger treated rats, untreated rats served as controls; For Acephate + Ginger, Acephate served as control

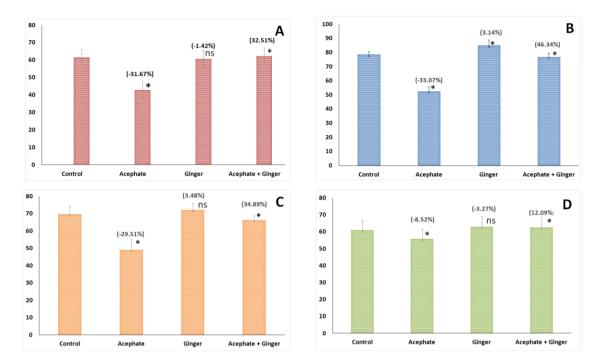

Fig. 1. Effect of ginger powder on selected sperm parameters of acephate treated rats; A:

Sperm count; B: Sperm motility; C: Sperm viability; D: Number of tail coiled sperm

Bars are mean ± S.D. of eight rats. Values in parenthesis on bars indicate percentage change from controls.

Bars with * differ significantly from control at p < 0.05; ns = non significant. For evaluation of 'p' and percent change, for Acephate treated and Ginger treated rats, untreated rats served as controls; For Acephate + Ginger, Acephate served as control

Table 2. Effect of ginger (G) powder on testicular 3β- Hydroxy steroid dehydrogenase and 17β- Hydroxy steroid dehydrogenase enzymes and serum Testosterone levels in acephate (ACE) treated rats

Parameter	Control	ACE	G	ACE + G
3β- HSD (µmoles of	0.89 ±0.12	0.61 ±0.09	0.92 ^{ns} ±0.41	0.87 * ±0.81
NADPH converted to		(-31.46)	(3.37)	(42.62)
NADP/mg protein/min)		,	, ,	, ,
17β- HSD (µmoles of	0.44 ± 0.04	0.32 ±0.06	$0.46^{ns} \pm 0.04$	0.42 * ±0.05
NADPH converted to		(-27.27)	(4.54)	(31.25)
NADP/mg protein/min)		,	, ,	, ,
Testosterone (ng/ml)	7.54 ± 0.24	$2.11^{^{*}} \pm 0.07$	$7.23^{\text{ns}} \pm 0.35$	4.91 [*] ± 0.58
		(-72.01)	(-14.6)	(-8.35)

Values are mean \pm S.D. of eight rats; Values in parenthesis are percentage change from controls; Values with * differ significantly from control at p < 0.05; ns = non significant; For evaluation of 'p' and percent change, for Acephate treated and Ginger treated rats, untreated rats served as controls; For Acephate + Ginger, Acephate served as control

Testis of control rats showed apparently normal architecture of seminiferous tubules as indicated by epithelial layer as basement membrane, and also showing various stages of germ cells (Fig. 2A). The morphology of testis in acephate administered rats exhibited signs of disruption as evidenced by rupture in epithelium, and necrosis of spermatogenic cells. In addition, a marked reduction in the number of spermatocytes, spermatids, and spermatozoa were also

observed in testis of acephate treated rats (Fig. Whereas restoration of testicular architecture accompanied by various stages of spermatogenic cells were observed in testis of rats co-treated with acephate plus ginger (Fig. as compared to acephate treated group. On the other hand, no significant noticed in the testicular changes were architecture of ginger treated rats over controls (Fig. 2D).

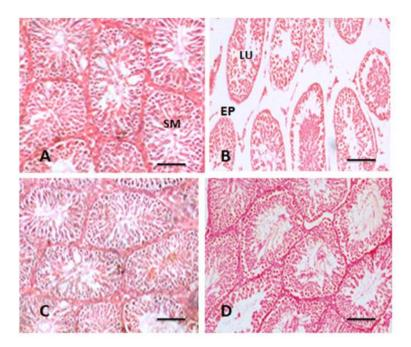

Fig. 2. Photographs testicular architecture of control rats (A) and acephate treated rats (B), Ginger (C) and Acephate + Ginger treated rats (D). SM = sperm; EP = epithelium; Lu = lumen;. Scale bar = 25 μm

4. DISCUSSION

The results indicated that supplementation of ginger restored male reproductive health in rats treated with acephate as indicated by a) increase in testis and accessory sex organ weights, b) enhanced epididymal sperm endpoints such as sperm motility, sperm viability and sperm membrane integrity, c) increase in circulatory levels of testosterone and d) recovery of testicular architecture.

Testis plays a key role as exocrine and endocrine organ of male reproductive tract [45]. It comprises of three major cells, the germ cells, the Sertoli cells and the Levdig cells. Among the testicular cells, the Sertoli cells sustain germ cells thereby promote spermatogenesis, while the Leydig cells play an essential role in [45]. testosterone biosynthesis Acephate exposure caused a reduction in testicular spermatogenesis and steroidogenesis in rats, suggesting that acephate intoxication can able to induce cellular toxicity at various levels of testicular cells, germ cells, the Sertoli cells and the Leydig cells. Furthermore, it has been shown that the testicular mass represents differentiated spermatogenic cells [46,47]. The disruption of testicular architecture in acephate treated rats might cause abnormal sperm production due to germ cell loss and thereby attributed to reduced testicular weiaht. Moreover. abnormal spermatogenesis could be attributed to the improper support to the germ cells by the Sertoli cells [48,49]. Previously, it has been shown that degeneration of germinal epithelium leads to reduced number of spermatogenic cells and consequently inhibits spermatogenesis [13]. Morphological alterations in testis associated with reduced spermatogenesis during OPs intoxication was previously reported [50]. In addition, acephate exposure over a period of 60 days caused a reduction in the weights of accessory sex organs in rats. This could be linked to the reduced bioavailability of testosterone in acephate treated rats [18,19] because the structural and functional integrity of male reproductive tract largely depends on adequate supply of androgens [51]. Thus, reproductive weights, reduced organ spermatogenesis and epididymal sperm maturation events in acephate treated rats could be associated with inadequate supply of androgens [13,18,19,21]. Accordingly, we found a significant reduction in the circulatory levels of testosterone acephate treated in Testosterone biosynthesis depends on a cascade of enzymes including 3β-HSD and 17β-HSD [52] which are classically known as testicular steroidogenic marker enzymes. The findings of this study indicated that the activity of testicular steroidogenic marker enzymes showed

a marked reduction in acephate treated rats, suggesting that 3B-HSD and 17B-HSD might be susceptible targets during acephate exposure [21]. Our findings also support the findings of earlier studies [13,18,19] wherein these authors demonstrated that acephate exposure deteriorate testicular spermatogenesis steroidogenesis in experimental animals. Based on the findings i.e. reduction in circulatory levels of testosterone associated with reduced activity testicular steroidogenic enzymes, it could be hypothesized that acephate intoxication negatively targets biosynthetic machinery of Leydig cells in rats. This notion is supported by previous studies [21,53]. Previous studies have shown that OPs such as can able to interfere dimethoate testosterone biosynthesis via disrupting StAR protein, steroidogenic acute regulatory protein which channels cholesterol (a precursor of testosterone) from outer to inner mitochondrial surface [53]. However recently, in vitro studies shown that acephate exhibits similar properties like dimethoate and thus down-regulate the expression of StAR, luteinizing hormone receptor and 3β-HSD in rat immature testicular Leydig cells [21].

One of the important findings of this study revealed that the supplementation of ginger powder (via gavage) ameliorated acephate induced reproductive toxicity in adult male rats. Significant increase in the weights reproductive organs in acephate plus ginger treated rats might reflect steroidogenic properties of ginger [31,34-37,54]. Interestingly, earlier studies reported that supplementation of Z. officinale significantly increased weights of testes and epididymal α-glucosidase activity in rats [33]. Ginger supplementation significantly enhanced the sperm count suggesting amelioration of spermatogenesis testicular and significant increase in sperm viability, sperm motility and membrane integrity sperm suggesting amelioration of epididymal sperm maturation events in rats subjected to both acephate plus ginger in rats. Protective effects of ginger against a range of spermatotoxic agents was also previously reported [31, 33, 35]. Studies related to the effect of ginger on male reproduction in rodents have shown that the exogenous supplementation of ginger might be linked to the enhancement of sperm motility and its viability via promoting epididymal and vas deferens functions [30,35,54,55]. Though the exact mechanism of action of ginger on elevated serum testosterone levels associated with enhanced

spermatogenesis testicular and maturation events cannot be determined from the current study, based on the findings and also available information from the literature, we hypothesize the protective effect of ginger could underlie three potential mechanisms: ginger supplementation acts at two important levels, testosterone biosynthesis and elevation of antioxidants [56]. With regards to testosterone biosynthesis, andrological studies have shown that the supplementation of ginger elevated cholesterol levels which in turn acts as a seminal factor for the biosynthesis of testosterone [29] it has been further shown that supplementation of ginger could act at the level of pituitary gland for the synthesis of luteinizing hormone which in turn triggers testosterone production from the Leydig cells of experimental models [30]. Surprisingly, in vitro studies demonstrated that acephate down regulate the expression of cholesterol channeling StAR protein, luteinizing hormone receptor and 3B-HSD in the Leydig cells isolated from immature rats [21]. Piecing the data, it might be assumed that the supplementation of ginger can stimulate Leydig cell steroidogenesis which consequently to enhanced circulatory levels testosterone in rats co-administered with ginger and acephate. With regard to antioxidants, it has been shown that ginger root comprises of several bioactive compounds with antioxidant properties including gingerols, zingiberene, zingerone, glucosides-6-gingerdiol, and flavonoids [57]. Previously, it has been shown that acephate intoxication provokes oxidative stress in the testis of rats [20]. Thus, we propose that the antioxidant properties of ginger could protect the testis against acephate induced oxidative damage which in turn ameliorated testicular architecture in rats. On the other hand, with regards to spermatogenesis, several studies have shown that the supplementation of ginger promotes sperm production, prevents testicular apoptosis in experimental models [30,58].

5. CONCLUSION

Finally, based on the results it can be concluded that the supplementation of ginger mediated amelioration of reproductive organ weights, spermatogenesis, and sperm maturation events could be attributed to the maintenance of adequate bioavailability of testosterone in rats co-administered with acephate and ginger. Further, studies are in progress to elucidate the molecular mechanisms that underlie ginger

mediated protection against acephate induced testicular toxicity in rats.

CONSENT

It is not applicable.

ETHICAL APPROVAL

The experiments were conducted in accordance with the guidelines of the Committee for the Purpose of Control and Supervision on Experiments on Animals [37] Government of India and approved by the Institutional Animal Ethical Committee, SPMVV, Tirupati

ACKNOWLEDGEMENTS

The authors are thankful to the Head, Department of Biotechnology, Tirupati for providing the laboratory facilities. We thank to Prof. P. Sreenivasula Reddy, Dept. of Zoology, S.V. University, Tirupati for providing laboratory facilities to execute some parameters related to experiments. Authors are also thankful to DST-CURIE, Central Instrumentation Facility, Sri Padmavati Mahila Visvavidyalayam (Women's University) Tirupati, for providing permission to utilize equipments.

COMPETING INTERESTS

Authors have declared that no competing interests exist.

REFERENCES

- 1. Jenardhanan P, Pannerselvam M, Mathur PP. Effect of environmental contaminants on spermatogenesis. Seminars in Cell and Develop Boil. 2016;(6):126-40.
- Mima M, Greenwald D, Ohlander S. Environmental Toxins and Male Fertility. CurrUrol Rep. 2018;19(7):50. DOI: 10.1007/s11934-018-0804-1. PMID: 29774504.
- 3. Krzastek SC, Smith RP. Nontestosterone management of male hypogonadism: an examination of the existing literature. Transl Androl Urol. 2020;9(2): S160-70.
 - DOI: 10.21037/tau.2019.11.16.
- 4. Ferdinand N, Pierre W, Augustave K, Joseph NM, Henry FD, Kamtchouing P et al. Effect Of Dimethoate (An Organophosphate Insecticide) on the

- reproductive system and fertility of adult male rat. American J Pharmacol and Toxicol. 2014;9(1):75-83.
- Peiris DC, Dhanushka T. Low doses of chlorpyrifos interfere with spermatogenesis of rats through reduction of sex hormones. Environ Sci Pollut Res Int. 2017; 24(26):20859-67.
 - DOI: 10.1007/s11356-017-9617-x. Epub 2017 Jul 18. PMID: 28721614.
- Ganga UK, Hemalatha C, Kishori B. Protective role of date fruit extract against Chlorpyrifos-induced reproductive toxicity in albino male rats. International J Green Pharm. 2018;12 (1):113-19.
- Costa LG. Current issues in organophosphate toxicology. Clin Chim Acta. 2006;366:1–13.
- 8. Colborn T. A case for revisiting the safety of pesticides: A closer look at neurodevelopment. Environ Health Perspectives. 2006;1(114): 10-17.
- Peiris-John RJ, Wickremasinghe R. Impact of low-level exposure to organophosphates on human reproduction and survival. Trans R Soc Trop Med Hyg. 2008;102(3):239-45.
- Jeng HA. Exposure to endocrine disrupting chemicals and male reproductive health. Front Public Health. 2014;2:55.
 - DOI: 10.3389/fpubh.2014.00055. PMID: 24926476; PMCID: PMC4046332.
- 11. Food and Drug Administration's (FDA). Pesticide residue monitoring program; 1987.
- Padungtod C, Hassold TJ, Millie E, Ryan LM, Savitz DA, Christiani DC, et al. Sperm aneuploidy among Chinese pesticide factory workers: Scoring by the FISH method. Am J Ind Med. 1999;26(2):230–38.
- Farag AT, Eweidah MH, El-Okazy AM. Reproductive toxicology of acephate in male mice. Reprod Toxicol. 2000;14(5): 457-62.
- Sing AK, Jiang Y. Effect of acephate on Testicular functions of Albino rats. J Appl Toxicol. 2002;22(5):279–91.
- Bhadaniya AR, Joshi DV, Patel BJ, Kalaria VA, Padodara RJ, et al. Toxicopathological studies on experimentally induced acephate toxicity in Wistar rats (Rattusnorvegicus). Wayamba J Animal Sci. 2012;4:451-458.

- Palkhade R, Yadav S, Mishra S, Muhamed J. Acute oral toxicity of pesticide combination (acephate 50% and imidacloprid 1.8% as active ingredients) in Sprague-Dawley rats. Veterinary World. 2018;11(9):1291-97.
- Singh KK, Das MM, Samanta AK, Kundu SS, Sharma SD.Evaluation of certain feed resources for carbohydrate and protein fractions and in situ digestion characteristics. Indian J. Anim. Sci. 2002; 72(9):794-97.
- Joshi SV, Vyas BA, Shah PD, Shah DR, Shah SA, Gandhi TR. Protective effect of aqueous extract of *Oroxylum indicum* Linn. (root bark) against DNBS-induced colitis in rats. Indian J Pharmacol. 2011;43(6):656-61.
- 19. Joshi SC, Sharma P. Effect of acephate on sex hormone, sperm dynamics and Fertility in male albino rats. Research J Pharma Boil Chem. 2012;3(2):137-46.
- 20. Jasuja ND, Sharma P, Joshi SC. Ameliorating effect of *Withania somnifera* on acephate administered male albino rats. African Journal of Pharmacy and Pharmacology. 2013;7(23):1554-59.
- 21. Wang Y, Dong Y, Siwen Wu, Zhu Q, Xiaoheng Li, Shiwen Liu, Tongliang Huang, Huitao Li, Ren-Shan Ge. Acephate interferes with androgen synthesis in rat immature Leydig cells. Chemosphere; 2019.
 - DOI:10.1016/j.Chemosphere.2019.125597.
- 22. Malviya, N, Jain S, Gupta VB, Vyas S. Recent studies on aphrodisiac herbs for the management of male sexual dysfunction A Review. Acta Poloniae Pharmaceutica. 2011;68(1):3-8.
- 23. Khojasteh SMB, Khameneh RJ, Houresf M, Yaldagard E. A Review on Medicinal Plants Used for Improvement of Spermatogenesis. Biol Med (Aligarh). 2016;8: 292.
 - DOI:10.4172/0974-8369.1000292
- 24. Dutta S, Sengupta P. Medicinal herbs in the management of male infertility. J Pregnancy Reprod. 2018;2(1):2-6.
- 25. Afzal M, Al-Hadidi D, Menon M, Pesek J, Dhami M. S. Ginger: An ethnomedical, chemical and pharmacological review. Drug Metabol Drug Interact. 2001;18(3-4):159–90.
- 26. Ali B. H, Blunden G, Tanira M. O, Nemmar A. Some phytochemical, pharmacological and toxicological properties of ginger (*Zingiber officinale* Roscoe): A review of

- recent research. Food Chem Toxicol. 2008;46(2):409–20.
- Chinedu I, Jivini S Z. Medicinal Properties of Ginger and Garlic: A Review. Curr Trends Biomedical Engg Biosci. 2019;18(2):555985.
 - DOI: 10.19080/CTBEB.2019.18.555985
- Sharma G, Nath R, Gill K. Effects of ethanol on cadmium-induced lipid peroxidation and antioxidant enzymes in rat liver. Biochem Pharmacol. 1991;1:9– 16.
- 29. Kamtchoving P, Mbongue GY, Fndio T, Dimo H, Jatsa B. Evaluation of androgenic activity of *Zingiber officinale* and Pentadiplandrabrazzeana in male rats. Asian J Androl. 2002;4(4):299-301.
- 30. Khaki A, Fathiazadf F, Nouri M, Khaki A, Chelar C, Ozanci, Ghafari-Novin M, Hamadeh M. The Effects of Ginger on Spermatogenesis and Sperm parameters of Rat. Iranian J. Reprod. Med. 2009;7(1): 7–12.
- 31. Zahedi A, Khaki A, Ahmadi AH, Rastegar H, Rezazadeh S. *Zingiber officinale* protective effects on gentamicin's toxicity on sperm in rats. J Medicinal Plants. 2010; 9(35):93–98.
- 32. Sakr S, Badawy G. Effect of ginger (*Zingiber officinale* R.) on metiraminhibited spermatogenesis and induced apoptosis in albino mice, J Appl Pharm Sci. 2011:4:131-36.
- Amin A, Hamza AA. Effects of Rosell and ginger on cisplatin- induced reproductive toxicity in rats. Asian J. Androl. 2006;8(5): 607-12.
- Sabik LME, Abd El-Rahman SS. Alphatocopherol and ginger are protective on Cyclophosphamide-induced gonadal toxicity in adult male albino rats. Basic Appl Pathol. 2009;2(1):21-29.
- 35. Morakinyo AO, Achema PU, Adegoke OA. Effect of *Zingiber officinale* (Ginger) on sodium arsenite-induced reproductive toxicity in male rats. Afr J Biomed Res. 2010;13(1):39-45.
- 36. Riaz F, Khan UA, Ayub M, Shaukat S. Protective role of ginger on lead induced derangement in plasma testosterone and luteinizing hormone levels of male Sprague Dawley rats. Journal of Ayub Medical College, Abbottabad: JAMC. 2011;23(4): 24-27. PMID: 23472404.

- Committee for the Purpose of Control and Supervision on Experiments on Animals, (CPCSEA).Government of India guidelines for laboratory animal facility. Ind J Pharmacol. 2003;35:257-74.
- 38. Clermont Y. Kinetics of spermatogenesis in mammals: seminiferous epithelium cycle and spermatogonial renewal. Physiol Rev. 1972;52:198–236.
- Belsey MA, Moghissi KS, Eliasson R, Paulsen CA, Callegos AJ, Prasad MR. Laboratory manual for the examination of human semen and semen-cervical mucus interaction. Singapore: Press concern. 1980;10.
- 40. Talbot P, Chacon RS. A triple stain technique for evaluating normal acrosome reaction of human sperm. J Exp Zool.1981; 215:201-8.
- 41. Jeyendran RS, Van der Ven HH, Zaneveld LJ. The hypoosmotic swelling test: An update. Arch Androl. 1992;29(2):105-16.
- 42. Bergmayer HU. Methods of enzymatic analysis. In: Bergmayer HU, editor. Verlag Chemie Weinheim, New York: Academic Press. 1974;447-89.
- 43. Bancroft G, Stevens L. A theory and practice of histology technique. USA. Churchili Livingston Publisher.; 2nd Ed. 1982;5:842-518.
- Rao PN, De la Peha A. Goldzieher JW. Antisera for radioimmunoassay of 17a ethynylestradiol and mestranol. Steroids. 1974;24:803.
- 45. Hedger, MP, De Kretser, DM, Leydig cell function and its regulation. In The genetic basis of male infertility. Springer-Verlag London Ltd., Berlin Germany. 2000;69 110.
- 46. Chapin RE, Sloane RA, Haseman JK. The relationships among reproductive endpoints in Swiss mice, using the reproductive assessment by continuous breeding database. Fund Appl Toxicol. 1997;38:129-42.
- 47. Takahashi O, Oishi S. Testicular toxicity of dietary 2,2-bis (4hydroxyphenyl) propane (bisphenol A) in F344 rat. Arch Toxicol. 2001;75(1):42-51.

- Monsees TK, Franz M, Gebhardt S, Winterstein U. Sertoli cells as a target for reproductive hazards. Andrologia. 2000; 32(4-5):239-46
- 49. Li DT, Bai LP, Cai X, Yu SM. Role of Sertoli cells in regulating spermatogenesis: An update. Zhonghua Nan Ke Xue. 2018; 24(9):829-833. Chinese. PMID: 32212463.
- 50. Bustos OE, Gonzalez HP. Effect of a single dose of malathion on spermatogenesis in mice. Asian J Androl. 2003; 5(2):105-7.
- 51. Mann T. Secretory function of the prostate, seminal vesicle, and other male accessory organs of testis. J Reprod Fertil. 1974; 37(1):179-188.
- 52. Stephen J, Barbara W, Clark J. Testosterone Synthesis, Transport, and Metabolism. In: Androgens in Health and Disease. Editers. Carrie J. Bagatell and William J. Bremner.; 3-22.
- 53. Walsh LP, Webster DR, Stocco DM. Dimethoate inhibits steroidogenesis by disrupting transcription of the steroidogenic acute regulatory (StAR) gene. J Endocrinol. 2000; 167(2):253-63.
- 54. Memudu AE, Akinrinade ID, Ogundele MO, Duru F. Investigation of the androgenic activity of Ginger (*Zingiber officinale*) on the histology of the testis of adult Sparague Dawley rats. J Med Medical Sci. 2012;3(11):697 702.
- 55. Qureshi S, Shah AH, Tariq M, Ageel AM. Studies on herbal aphrodisiacs used in Arab system of medicine. Am J Chin Med. 1989;17(1-2):57-63.
- 56. Banihani SA. Ginger and Testosterone. Biomol. 2018;8(4):119.
- 57. An K, Zhao D, Wang Z, Wu J, Xu Y, Xiao G. Comparison of different drying methods on chinese ginger (*Zingiber officinale Roscoe*): Changes in volatiles, chemical profile, antioxidant properties, and microstructure. Food Chem. 2016;197Pt B:1292–1300.
 - DOI: 10.1016/j.
- 58. Amin A, Alaaeldin AH, Kambal A, Daoud S. Herbal extracts counteract cisplatin-mediated cell death in rat testis. Asian J Androl. 2008;10(2):291–7.

© 2021 Madhavi et al.; This is an Open Access article distributed under the terms of the Creative Commons Attribution License (http://creativecommons.org/licenses/by/4.0), which permits unrestricted use, distribution, and reproduction in any medium, provided the original work is properly cited.

Peer-review history:

The peer review history for this paper can be accessed here: https://www.sdiarticle4.com/review-history/73942